

CORRECTION

Open Access



Correction to: Clinical diversity of invasive cryptococcosis in AIDS patients from central China: report of two cases with review of literature

Yongxi Zhang¹, Brian Cooper², Xi'en Gui¹, Renslow Sherer² and Qian Cao^{1*}

Correction to: *BMC Infect Dis*

<https://doi.org/10.1186/s12879-019-4634-7>

After publication of the original article [1], we were notified that Figs. 1 and 2 has been misplaced. Hence, the position of the two pictures should be reversed.

Below you can find the figures in the correct sequence.

The original article has been corrected.

Author details

¹Department of Infectious Diseases, Zhongnan Hospital of Wuhan University, 169 Donghu Road, Wuhan 430071, China. ²Section of Infectious Diseases and Global Health, University of Chicago, 5841 S. Maryland Avenue, MC5065, Chicago, IL 60637, USA.

Published online: 19 December 2019

Reference

1. Zhang Y, et al. Clinical diversity of invasive cryptococcosis in AIDS patients from central China: report of two cases with review of literature. *BMC Infect Dis*. 2019;19:1003. <https://doi.org/10.1186/s12879-019-4634-7>.

The original article can be found online at <https://doi.org/10.1186/s12879-019-4634-7>

* Correspondence: qiancao2015@126.com

¹Department of Infectious Diseases, Zhongnan Hospital of Wuhan University, 169 Donghu Road, Wuhan 430071, China

Full list of author information is available at the end of the article



© The Author(s). 2019 **Open Access** This article is distributed under the terms of the Creative Commons Attribution 4.0 International License (<http://creativecommons.org/licenses/by/4.0/>), which permits unrestricted use, distribution, and reproduction in any medium, provided you give appropriate credit to the original author(s) and the source, provide a link to the Creative Commons license, and indicate if changes were made. The Creative Commons Public Domain Dedication waiver (<http://creativecommons.org/publicdomain/zero/1.0/>) applies to the data made available in this article, unless otherwise stated.



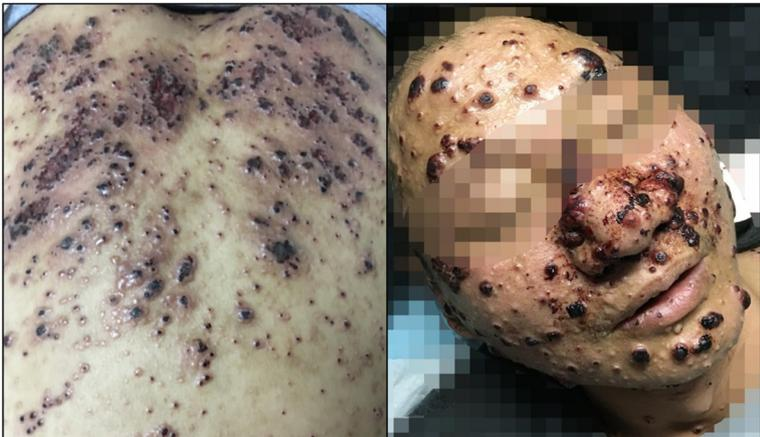

Fig. 1 Clinical images of the patient's skin lesions

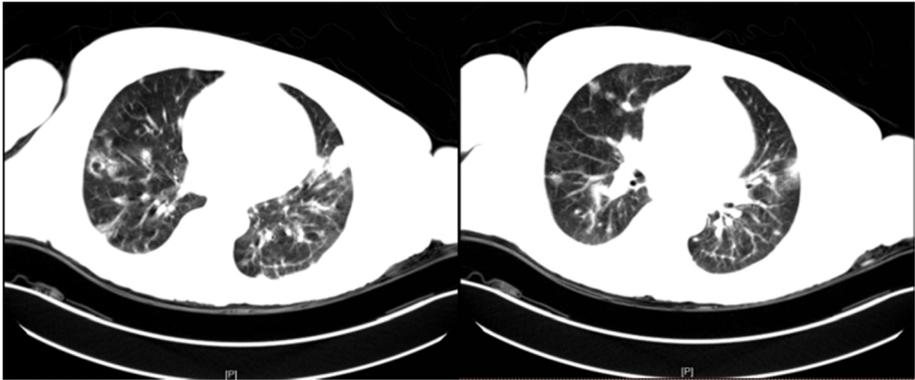

Fig. 2 Chest CT of the patient showed features of pulmonary infection, with localized emphysema at the right lower lung, and multiple mediastinal lymphadenopathy