# CORRECTION

# **Correction: Liver autotransplantation** and atrial reconstruction on a patient with multiorgan alveolar echinococcosis: a case report

Rexiati Ruze<sup>1,2†</sup>, Tiemin Jiang<sup>1,2†</sup>, Weimin Zhang<sup>3†</sup>, Mingming Zhang<sup>3</sup>, Ruiqing Zhang<sup>1</sup>, Qiang Guo<sup>1</sup>, Aboduhaiwaier Aboduhelili<sup>1</sup>, Musitapa Zhayier<sup>1</sup>, Ahmad Mahmood<sup>1</sup>, Zhaoxia Yu<sup>4</sup>, Jianrong Ye<sup>5</sup>, Yingmei Shao<sup>1,2\*</sup> and Tuerganaili Aji<sup>1,2\*</sup>

Following publication of the original article [1], we have been notified that 3 documents were missing from the supplementary material .zip file:

Supplementary materials.pdf. Surgical procedures.mp4. En bloc resection.mp4.

This has now been added to the linked .zip file.

<sup>†</sup>Rexiati Ruze, Tiemin Jiang and Weimin Zhang contributed equally to this work.

The online version of the original article can be found at https://doi. org/10.1186/s12879-024-09545-0.

tuergan78@sina.com <sup>1</sup>Department of Hepatobiliary and Echinococcosis Surgery, Digestive and Vascular Surgery Center, The First Afliated Hospital, Xinjiang Medical University, Urumqi 830011, China <sup>2</sup>State Key Laboratory of Pathogenesis, Prevention and Treatment of High Incidence Diseases in Central Asia, Xinjiang Medical University, Urumgi 830011, China <sup>3</sup>Department of Cardiac Surgery, The First Afliated Hospital, Xinjiang Medical University, Urumqi 830011, China <sup>4</sup>Department of Critical Care Medicine, The First Afliated Hospital, Xinjiang Medical University, Urumqi 830011, China

<sup>5</sup>Department of Anesthesia, The First Afliated Hospital, Xinjiang Medical University, Urumqi 830011, China

The original article has been corrected.

Published online: 06 August 2024

#### References

Ruze, et al. BMC Infect Dis. 2024;24:659. https://doi.org/10.1186/ \$12879-024-09545-0

### **Publisher's Note**

Springer Nature remains neutral with regard to jurisdictional claims in published maps and institutional affiliations.

\*Correspondence: Yingmei Shao syingmei1@163.com Tuerganaili Aji

> © The Author(s) 2024. Open Access This article is licensed under a Creative Commons Attribution 4.0 International License, which permits use, sharing, adaptation, distribution and reproduction in any medium or format, as long as you give appropriate credit to the original author(s) and the source, provide a link to the Creative Commons licence, and indicate if changes were made. The images or other third party material in this article are included in the article's Creative Commons licence, unless indicated otherwise in a credit line to the material. If material is not included in the article's Creative Commons licence and your intended use is not permitted by statutory regulation or exceeds the permitted use, you will need to obtain permission directly from the copyright holder. To view a copy of this licence, visit http://creativecommons.org/licenses/by/4.0/. The Creative Commons Public Domain Dedication waiver (http://creativecommons.org/publicdomain/zero/1.0/) applies to the data made available in this article, unless otherwise stated in a credit line to the data.







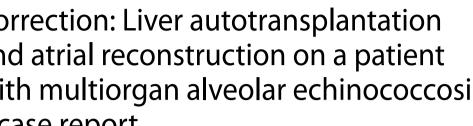

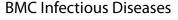

# **Open Access**