CASE REPORT





Non-small cell lung cancer with bone metastasis and pneumocystis pneumonia in a pregnant woman: a case report and literature review

Jie Hu¹, Yuantuan Yao¹, Jinjing Wang², Xiaoyun Fu^{1*} and Bao Fu^{1*}

Abstract

Background Cancer case during pregnancy is rare, but it is the second leading cause of maternal mortality.

Case presentation A-32-year old pregnant woman with a gestational age of 37 weeks was admitted to the hospital due to repeated coughing for 5 months. She received Veno-Venous Extracorporeal Membrane Oxygenation (V-V ECMO) treatment for severe hypoxemia after delivery. She was diagnosed with non-small cell lung cancer (NSCLC) with bone metastasis and pneumocystis pneumonia (PCP). She subsequently received anti-tumor therapy and anti-infective therapy. After treatment, her condition improved and she was weaned from ECMO. Two weeks after weaning ECMO, her condition worsened again. Her family chose palliative treatment, and she ultimately died.

Conclusions NSCLC is rare during pregnancy. At present, there is still a lack of standardized methods to manage these cases. For theses cases, the clinician should be wary of opportunistic infections, such as pneumocystis jirovecii (*P. jirovecii*) and Elizabethkingia spp. Specialized medical teams with abundant experience and multidisciplinary discussions from the perspectives of the patient's clinical characteristics as well as preferences are crucial for developing individualized and the best approach.

Keywords Non-small cell Lung cancer, Bone Metastasis, Pregnant woman, Pneumocystis jirovecii, Aumolertinib, Case report

Xiaoyun Fu zyyxyfxy@163.com Bao Fu fubao0607@126.com ¹Department of Critical Care Medicine, Affiliated Hospital of Zunyi Medical University, Dalian road 149, Zunyi city, Guizhou province, China ²Department of Pathology, Affiliated Hospital of Zunyi Medical University, Zunyi city, Guizhou province. China

Background

It is estimated that the morbidity of cancer during pregnancy is 1/2000-1/1000 [1]. To make matters worse, the morbidity of cancer among pregnant women is rising due to a high rate of smokers and an increased maternal age [2, 3]. The common complications during pregnancy include malignant tumors such as breast cancer, melanoma and lymphoma [4, 5]. Other cancers, such as lung cancer, typically occur in later life and are therefore rarely present simultaneously with pregnancy. Pregnant women suffering from cancer are considered high-risk pregnancies. Non-small cell lung cancer (NSCLC) is the



*Correspondence:

© The Author(s) 2023. **Open Access** This article is licensed under a Creative Commons Attribution 4.0 International License, which permits use, sharing, adaptation, distribution and reproduction in any medium or format, as long as you give appropriate credit to the original author(s) and the source, provide a link to the Creative Commons licence, and indicate if changes were made. The images or other third party material in this article are included in the article's Creative Commons licence, unless indicated otherwise in a credit line to the material. If material is not included in the article's Creative Commons licence, unless indicated otherwise in a credit line to the material. If material is not included in the article's Creative Commons licence and your intended use is not permitted by statutory regulation or exceeds the permitted use, you will need to obtain permission directly from the copyright holder. To view a copy of this licence, visit http://creativecommons.org/licenses/by/4.0/. The Creative Commons Dedication waiver (http://creativecommons.org/publicdomain/zero/1.0/) applies to the data made available in this article, unless otherwise stated in a credit line to the data.

most common type of lung cancer in pregnant women, accounting for approximately 85% of all gestational cancers [6]. The survival period of these patients is approximately 3 to 9 months, and 12% of patients die within the first month of postpartum delivery [6]. The causes of death for these patients are not only due to tumor factors, but also opportunistic infections. In 2004, de la Horra et al. demonstrated the presence of pneumocystis jirovecii (*P. jirovecii*) in NSCLC [7].

Case presentation

A 32-year-old female was admitted to the hospital on 2022-04-14 due to "repeated cough for 5 months, shortness of breath for 1 week, and aggravation for 1 day after delivery". Five months ago, she had recurrent cough, less sputum, mainly dry cough, and no fever. She coughed about 30 times a day, lasting 2–3 min each time. She was treated in the local hospital without imaging examination. One week before admission to our hospital, she underwent the lower segment caesarean section under epidural anesthesia in the local hospital due to the hypoxemia and reduced fetal movement (Gestational age: 37 weeks). She was immediately transferred to our hospital for hypoxemia. She had no history of chronic disease.

Physical examination: temperature (T) 36.6 $^{\circ}$ C, heart rate (HR) 110 / min, respiratory rate (RR) 35 / min, blood pressure (BP)132 / 92mmHg, pulse oxygen saturation (SpO₂) 81% (Oxygen concentration 100%, endotracheal intubation ventilator assisted breathing). She was conscious, and has cyanosis on her lips and nails. The respiratory sounds of both lower lungs were reduced, and scattered wet rales were heard in both lungs. On April 14th, 2022, the chest CT of the local hospital showed multiple exudative lesions in both lungs, multiple bone destruction in the thoracic vertebrae, and pathological fracture of the 7th rib on the right and the 2nd and 6th ribs on the left (Fig. 1A and B).

The blood routine showed white blood cell count (WBC)14.35×10⁹ /L, hemoglobin (HGB)138 g/L, platelet count (PLT)172×109 /L on admission. Myocardial enzymes: creatine kinase 378 U / L, creatine kinase isoenzyme 48 U / L, lactate dehydrogenase 403U/ L. C-reactive protein 168 mg / L, procalcitonin 0.26 µg/L, BNP 258ng/L. There was no abnormality in liver function and renal function. Arterial blood gas analysis: PH 7.32, PCO₂ 35.6mmHg, PO₂ 65mmHg, Lac1.9mmol/L, HCO3-21.4mmol/L, BE-6.6mmol/L. Bedside color Doppler echocardiography showed that the size of each atrium and ventricle was normal, with ejection fraction 58%, and left ventricular diastolic function was slightly decreased. B-ultrasound showed diffuse b-lines in both lungs. The absolute number of lymphocyte immune CD4 cells was 176/ μ Mol/L, the absolute number of CD8 cells was 148/ $\mu Mol/L,$ the absolute number of CD3 cells was 348/

 μ mol/L, CD4/ CD8 1.19. Th1 / Th2 subsets: (interleukin) IL-2 10.84pg/ml, IL-4 7pg/ml, IL-6 142.2pg/ml, IL-10 13.11pg/ml, tumor necrosis factor-α (TNF-α) 4.9pg/ml, interferon- γ (IFN- γ) 11.06pg/mL. There were no abnormalities in lung tumor markers and female tumor associated antigens. The serum (1–3)-β-D-glucan was 10pg / ml (-). Diagnosis: (1) Severe pneumonia; (2) pulmonary tuberculosis? (3) Lung tumor with bone metastasis? (4) Acute respiratory distress syndrome (ARDS); (5) Acute respiratory failure.

After admission, she was intubated and assisted by a ventilator (Volume control ventilation(VCV): Tidal volume 200ml, Positive end expiratory pressure (PEEP)12cmH2O, Respiratory rate 25/min, FiO2 100%). Under adequate sedative and analgesic muscle relaxants, her $PaO_2/FiO_2 < 100 \text{ mmHg}$, driving pressure > 15 cmH₂O, and platform pressure>30 cmH₂O. After prone position ventilation, the patient's oxygenation improved marginally. Due to persistent hypoxemia, she received VV-ECMO therapy (rotation speed 2500 rpm, flow rate 3.9-4.0 L/min, air flow rate 2.3 L/min) 1 day after admission. She received anti-infection treatment with Cefoperazone Sodium and Sulbactam Sodium for Injection (3.0 g, q8h)+Capofenzine(70 mg initial dose, 50 mg qd) after admission. Due to the presence of bone destruction in the patient, tuberculosis infection could not be excluded. Three times of acid-fast bacilli staining in sputum were all negative. The tuberculosis t-cell spot test was also negative. In order to further clarify the etiology, she underwent fiber optic brochodcopy at the bed side 2 days after admission. The alveolar lavage fluid was sent out for Next Generation Sequencing (NGS) and pathological examination. Under the microscope, each bronchi was unobstructed, and inflammatory congestion can be seen in all segments of the bronchi. One day later, NGS results showed that there were 25 sequences of Klebsiella pneumoniae, 1254 sequences of P. jirovecii and 10 sequences of Cryptococcus neoformans. We adjusted the anti-infection regimen to Cefoperazone Sodium and Sulbactam Sodium (3.0 g q8h), caspofungin (50 mg, qd) and compound sulfamethoxazole tablets (0.4 g:80 mg) 4 tablets q6h. On April 18, 2022 (alveolar lavage fluid), pathological examination showed a large number of heterotypic cells and malignant tumor cells (Fig. 2A C). Non-small cell carcinoma was considered (Fig. 2D F). The epidermal growth factor receptor (EGFR) detection suggested exon-19,19-del mutation. On April 20th, she began to receive anti-tumor treatment with aumolertinib (110 mg qd). After 10 days of treatment with aumolertinib, the ventilator parameters were significantly improved, and ECMO was successfully withdrawn on the 16th day. No complications occurred during ECMO treatment. After undergoing anti-infection treatment, her procalcitonin levels dropped to the normal range, with C-reactive protein

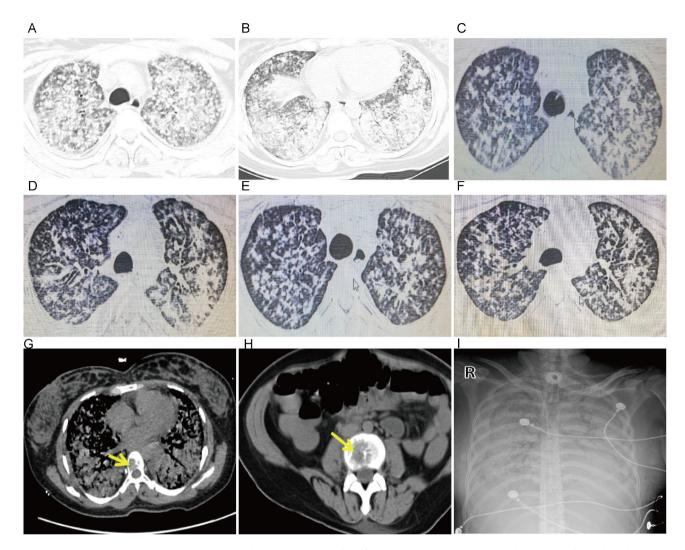

Fig. 1 Changes in chest imaging during the patient's hospitalization. (A and B) After delivery, the patient's chest CT showed multiple exudative lesions in both lungs, multiple vertebral bone destruction in the thoracic vertebrae, and fractures in the 7th rib on the right and 2nd and 6th rib on the left. (C and D) On May 2, the reexamination of chest CT showed that multiple patchy high-density shadows were seen in both lungs, with blurred edges. (E and F) On May 9, re-examination of chest CT revealed fewer bilateral lung lesions compared to May 2nd. (G and H) The reexamination of spinal CT showed that multiple thoracic and lumbar vertebrae were damaged. (I) On May 19th, a bedside chest X-ray revealed diffuse exudative lesions in both lungs

of 50 mg / L and IL-6 levels of 25pg/ml. After ECMO removed, her oxygenation index was 188 to 266mmHg with invasive ventilator assisted ventilation. On May 2th, the reexamination of chest CT showed multiple patchy high-density shadows in both lungs. (Figure 1C and D), and the spinal CT showed multiple lesions in the thoracic and lumbar vertebrae (Fig. 1G H).

On May 9th, re-examination of chest CT revealed fewer bilateral lung lesions compared to May 2nd (Fig. 1E F). On May 17th, 2022, her ARDS symptoms worsened again and her oxygenation index was <100mmHg. Sputum culture (specimen 05–18) showed Elizabethkingia spp. The antibiotics were adjusted to Cefoperazone / sulbactam (3.0 g q6h), Linezolid(600 mg, q12h), Kapofungin (50 mg, qd), compound sulfamethoxazole tablets (0.4 g:80 mg) 4 tablets q6h and Tigecycline (100 mg, q12h). However, her lung condition did not improve significantly. On May 19th, a bedside chest X-ray revealed diffuse exudative lesions in both lungs (Fig. 1I). On May 28th, her family chose palliative treatment. Unfortunately, she died on May 28th. The treatment process and medication situation of the patient are detailed in Fig. 2G.

Discussion and conclusions

Lung cancer during pregnancy is relatively rare, and a case of lung cancer in pregnancy with severe pneumonia is extremely rare. The patient developed cough before delivery and suffered severe hypoxemia after delivery. The first chest CT after delivery showed multiple exudative lesions in both lungs. Initially, she was diagnosed as severe pneumonia with ARDS. NGS in alveolar lavage fluid indicated pneumocystis jiroveci infection. However,

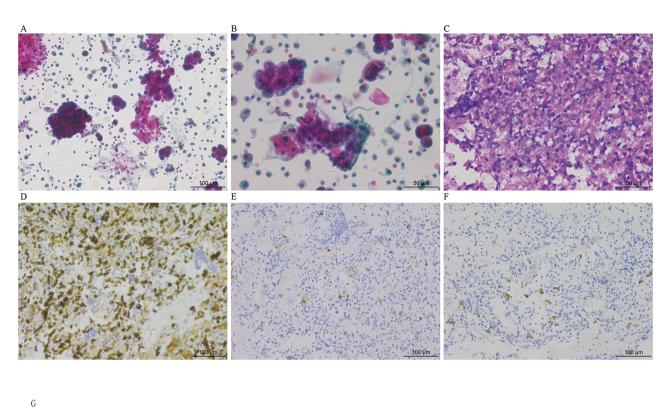

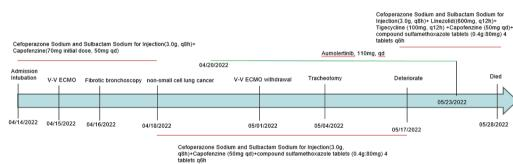

Fig. 2 Pathological examination of alveolar lavage fluid. (A-C) A large number of atypical cells can be seen in the alveolar lavage fluid. (D-F) Immunohistochemical examination supports lung adenocarcinoma. (G) The patient's treatment process and medication

pneumocystis pneumonia (PCP) could not fully explain the multiple vertebral bone destruction in the thoracic spine. After excluding tuberculosis infection, we found tumor cells in the bronchoalveolar lavage fluid. Finally, immunohistochemical results confirmed non-small cell lung cancer (NSCLC).

NSCLC is the most common histological type, accounting for 80–85% of all gestational cancers [8]. Smoking is associated with about 90% of lung cancer cases, but there are other recognized reasons, such as radon, asbestos, chromium, family history and dietary factors. The patient has no smoking history, but has a family history of lung cancer. Her sister and mother died of lung cancer. This disease mostly occurs in elderly people over 65 years old, with only 2% of cases occurring in people under 45 years old [9]. Therefore, we speculate that the patient suffered from lung cancer related to her family history.

The patient presented with severe hypoxemia on admission. Her admission CT showed exudative lesions in both lungs and elevated infection indicators, therefore she was diagnosed with severe pneumonia. Her chest CT showed bone destruction of the thoracic vertebrae and multiple rib fractures, which cannot exclude tuberculosis. Therefore, she also received anti-tuberculosis treatment. The subsequent alveolar lavage fluid NGS showed *P. jirovecii* infection. The results of multiple sputum and alveolar lavage fluid showed that acid fast bacilli were negative in the smears. Tuberculosis treatment was not continued in the subsequent treatment of the patient.

Patients suffering from PCP may be related to immune deficiency caused by tumors. The levels of CD3 and CD4 significantly decreased when the patient was admitted, indicating a decrease in her immune function. A previous study has reported that the relationship between P. jirovecii and NSCLC [7]. Although the nature of the association between the two is not yet clear, either tumor specificity promotes infection or induces infection. The level of (1-3)- β -D-glucan on admission was not consistent with the NGS results. A Previous study has shown that in patients with a high likelihood of PCP, the sensitivity of (1-3)- β -D-glucan is not sufficient to rule out infection [10]. Her sputum culture result during the deterioration of the condition was Elizabethkingia spp. This bacterium is a rare Gram negative aerobic opportunistic bacterium that settles in water supply systems such as sinks and faucets [11]. According to reports, the emergence of this bacteria may be related to the over usage of colistin [12]. Due to its ability to acquire multiple drug resistance and strong survival ability, this bacterium can be transmitted between patients through human/lifeless storage materials in hospital environments. For this patient, low immunity, ventilator use, humidifiers, and intravascular catheters are risk factors for Elizabethkingia spp infection. Elizabethkingia spp is resistant to aminoglycosides β- Lactam drugs, carbapenems, and chloramphenicol [13]. Although we used multiple antibiotics in combination based on drug sensitivity results, the effect was poor. The reason for the poor effectiveness of antiinfection treatment may be related to the patient's tumor history and low immunity.

Almost half of the patients receive anti-tumor treatment after childbirth [6], and only about 24% of patients receive treatment during pregnancy. Platinum based solutions are the most commonly used combination. Due to harmful or fatal effects on the fetus, systemic chemotherapy should be avoided in the early stages of pregnancy [6]. Tyrosine kinase inhibitors are usually not recommended during pregnancy. The oncogene rearrangement of the anaplastic lymphoma kinase (ALK) gene accounts for 5% of cancer (NSCLC) cases [14-16]. Therefore, ALK inhibitors have become the standard treatment form for metastatic ALK positive NSCLC [17]. However, ALK inhibitors are contraindicated during pregnancy [18]. Erlotinib and gefitinib have been reported for use in pregnant lung cancer [6]. The patient's EGFR test revealed Exon-19,19-Del mutations. Therefore, this patient received targeted therapy with aumolertinib. Molecular targeted therapy has become the new modality of precision therapy for NSCLC. The most commonly used drug type for treating non-small cell lung cancer is epidermal growth factor receptor tyrosine kinase inhibitors (EGFR TKIs). Compared with traditional platinum containing dual drug chemotherapy, the first generation ((gefitinib [19], erlotinib [20, 21] and icotinib [22] and the second generation EGFR TKIs (afatinib [23, 24] and dacomitinib [25]) can provide clinical treatment benefits for advanced NSCLC patients with EGFR mutations. However, some patients may develop drug resistance after 9-14 months of treatment. The drug resistance mechanisms are complex and diverse, with EGFR T790M mutations being the most common, accounting for approximately 50% [26, 27]. The first drug approved for the treatment of acquired resistance mediated by EGFR T790M mutation in the third generation EGFR-TKI is osimertinib [28]. Aumolertinib is the second third generation EGFR-TKI in the world, which has high selectivity for EGFR sensitization and EGFR T790M resistance mutations [29]. After undergoing anti-infection and antitumor treatment, the patient successfully weaned ECMO.

Unfortunately, due to the worsening of the patient's condition, her family chose palliative treatment. We speculate that the deterioration of the patient's condition may be due to tumor progression and uncontrolled infection. 12% of women receiving treatment die within one month after giving birth, and 70% of women have a total survival period of several months [6]. Fortunately, the patient delivered a healthy baby. According to reports, 82% of pregnant women with cancer have given birth to normal newborns [6].

Non-small cell lung cancer is a common cancer during pregnancy. At present, there is still a lack of standardized methods to manage these cases. For theses cases, the clinician should be wary of opportunistic infections during cancer, such as *P. jirovecii* and Elizabethkingia spp. Specialized medical teams with abundant experience and multidisciplinary discussions from the perspectives of the patient's clinical characteristics as well as preferences are crucial for developing individualized and the best approach.

List of abbreviations

 NSCLC
 Non-small cell lung cancer (NSCLC)

 P. jirovecii
 Pneumocystis jirovecii

 PCP
 Pneumocystis pneumonia

 V-V ECMO
 Veno-venous extracorporeal membrane oxygenation

Acknowledgements

Thanks the patient and his family.

Authors' contributions

BF drafted the manuscript and performed the literature review. JH and YY retrieved the clinical and the image information. JW provided and analyzed the pathological information. XF designed the study and revised the manuscript. All authors contributed to the article and approved the final version of the manuscript.

Funding

No funding was received.

Data Availability

The authors stated that all the data and materials were true and available in the study.

Declarations

Ethics approval and consent to participate

There are no ethical/legal conflict involved in the article.

Consent to publish

Written informed consent was obtained from the patient's husband, her medical power of attorney, for publication of this case report. The patient provided Informed consent.

Competing interests

The authors declare no competing interests.

Received: 8 June 2023 / Accepted: 4 November 2023 Published online: 14 November 2023

References

- Amant F, Han SN, Gziri MM, Vandenbroucke T, Verheecke M, Van Calsteren K. Management of cancer in pregnancy. Best Pract Res Clin Obstet Gynaecol. 2015;29(5):741–53. https://doi.org/10.1016/j.bpobgyn.2015.02.006
- Acosta Rojas A, Collazo-Lorduy A, Remon J, Hernando Requejo O, Jimenez-Munarriz B, Rubio Rodriguez MC, De Castro J. Lung adenocarcinoma during pregnancy: 11-Year Follow-Up. Case Rep Oncol. 2020;13(2):892–5. https://doi. org/10.1159/000508360
- Komura M, Yagishita S, Nakamura K, Arano N, Takeshige T, Muraki K, Nagashima O, Izumi H, Tomita S, Sasaki S, et al. A case of a pregnant woman diagnosed as having ALK-rearranged lung adenocarcinoma. Vivo. 2018;32(5):1205–9. https://doi.org/10.21873/invivo.11365
- Pentheroudakis G, Pavlidis N. Cancer and pregnancy: poena magna, not anymore. Eur J Cancer. 2006;42(2):126–40. https://doi.org/10.1016/j. ejca.2005;10.014
- Schwab R, Anic K, Hasenburg A. Cancer and pregnancy: a Comprehensive Review. Cancers (Basel). 2021;13(12). https://doi.org/10.3390/ cancers13123048
- Mitrou S, Petrakis D, Fotopoulos G, Zarkavelis G, Pavlidis N. Lung cancer during pregnancy: a narrative review. J Adv Res. 2016;7(4):571–4. https://doi. org/10.1016/j.jare.2015.12.004
- de la Horra C, Varela JM, Fernandez-Alonso J, Medrano FJ, Respaldiza N, Montes-Cano MA, Calderon EJ. Association between human-pneumocystis Infection and small-cell lung carcinoma. Eur J Clin Invest. 2004;34(3):229–35. https://doi.org/10.1111/j.1365-2362.2004.01317.x
- Boussios S, Han SN, Fruscio R, Halaska MJ, Ottevanger PB, Peccatori FA, Koubkova L, Pavlidis N, Amant F. Lung cancer in pregnancy: report of nine cases from an international collaborative study. Lung Cancer. 2013;82(3):499– 505. https://doi.org/10.1016/j.lungcan.2013.09.002
- 9. Siegel RL, Miller KD, Jemal A. Cancer statistics, 2019. CA Cancer J Clin. 2019;69(1):7–34. https://doi.org/10.3322/caac.21551
- Del Corpo O, Butler-Laporte G, Sheppard DC, Cheng MP, McDonald EG, Lee TC. Diagnostic accuracy of serum (1–3)-beta-D-glucan for Pneumocystis Jirovecii Pneumonia: a systematic review and meta-analysis. Clin Microbiol Infect. 2020;26(9):1137–43. https://doi.org/10.1016/j.cmi.2020.05.024
- Thong ML, Puthucheary SD, Lee EL. Flavobacterium meningosepticum Infection: an epidemiological study in a newborn nursery. J Clin Pathol. 1981;34(4):429–33. https://doi.org/10.1136/jcp.34.4.429
- Sarathi S, Behera B, Mahapatra A, Mohapatra S, Jena J, Nayak S. Microbiological characterization and clinical facets of Elizabethkingia Bloodstream Infections in a Tertiary Care Hospital of Eastern India. Infect Drug Resist. 2023;16:3257–67. https://doi.org/10.2147/IDR.S409121
- 13. Lee JW, Sun B, Hanna M, Rihawi A. A case of community-acquired Elizabethkingia meningoseptica. Cureus. 2023;15(9):e45183. https://doi.org/10.7759/ cureus.45183
- De Smedt F, Dessy F, Carestia L, Baldin P, Nana FA, Clapuyt P, Boon V, Amant F, Mhallem Gziri M. A pregnant patient with ALK-positive non-small cell Lung cancer treated with alectinib: a case report and review of the literature. Oncol Lett. 2023;25(2):54. https://doi.org/10.3892/ol.2022.13640

- Page 6 of 6
- Shokoohi A, Al-Hashami Z, Moore S, Pender A, Wong SK, Wang Y, Leung B, Wu J, Ho C. Effect of targeted therapy and immunotherapy on advanced nonsmall-cell Lung cancer outcomes in the real world. Cancer Med. 2022;11(1):86–93. https://doi.org/10.1002/cam4.4427
- Cameron LB, Hitchen N, Chandran E, Morris T, Manser R, Solomon BJ, Jordan V. Targeted therapy for advanced anaplastic Lymphoma kinase (ALK)-rearranged non-small cell Lung cancer. Cochrane Database Syst Rev. 2022;1(1):CD013453. https://doi.org/10.1002/14651858.CD013453.pub2
- Larkins E, Blumenthal GM, Chen H, He K, Agarwal R, Gieser G, Stephens O, Zahalka E, Ringgold K, Helms W, et al. FDA approval: Alectinib for the treatment of metastatic, ALK-Positive Non-small Cell Lung Cancer following Crizotinib. Clin Cancer Res. 2016;22(21):5171–6. https://doi.org/10.1158/1078-0432.CCR-16-1293
- Paik J, Dhillon S. Alectinib: a review in Advanced, ALK-Positive NSCLC. Drugs. 2018;78(12):1247–57. https://doi.org/10.1007/s40265-018-0952-0
- Mok TS, Wu YL, Thongprasert S, Yang CH, Chu DT, Saijo N, Sunpaweravong P, Han B, Margono B, Ichinose Y, et al. Gefitinib or carboplatin-paclitaxel in pulmonary adenocarcinoma. N Engl J Med. 2009;361(10):947–57. https://doi. org/10.1056/NEJMoa0810699
- Zhou C, Wu YL, Chen G, Feng J, Liu XQ, Wang C, Zhang S, Wang J, Zhou S, Ren S, et al. Erlotinib versus chemotherapy as first-line treatment for patients with advanced EGFR mutation-positive non-small-cell Lung cancer (OPTIMAL, CTONG-0802): a multicentre, open-label, randomised, phase 3 study. Lancet Oncol. 2011;12(8):735–42. https://doi.org/10.1016/S1470-2045(11)70184-X
- Zhou C, Wu YL, Chen G, Feng J, Liu XQ, Wang C, Zhang S, Wang J, Zhou S, Ren S, et al. Final overall survival results from a randomised, phase III study of erlotinib versus chemotherapy as first-line treatment of EGFR mutation-positive advanced non-small-cell Lung cancer (OPTIMAL, CTONG-0802). Ann Oncol. 2015;26(9):1877–83. https://doi.org/10.1093/annonc/mdv276
- Shi YK, Wang L, Han BH, Li W, Yu P, Liu YP, Ding CM, Song X, Ma ZY, Ren XL, et al. First-line icotinib versus cisplatin/pemetrexed plus pemetrexed maintenance therapy for patients with advanced EGFR mutation-positive lung adenocarcinoma (CONVINCE): a phase 3, open-label, randomized study. Ann Oncol. 2017;28(10):2443–50. https://doi.org/10.1093/annonc/mdx359
- Kato T, Yoshioka H, Okamoto I, Yokoyama A, Hida T, Seto T, Kiura K, Massey D, Seki Y, Yamamoto N. Afatinib versus cisplatin plus pemetrexed in Japanese patients with advanced non-small cell Lung cancer harboring activating EGFR mutations: subgroup analysis of LUX-Lung 3. Cancer Sci. 2015;106(9):1202–11. https://doi.org/10.1111/cas.12723
- Park K, Tan EH, O'Byrne K, Zhang L, Boyer M, Mok T, Hirsh V, Yang JC, Lee KH, Lu S, et al. Afatinib versus Gefitinib as first-line treatment of patients with EGFR mutation-positive non-small-cell Lung cancer (LUX-Lung 7): a phase 2B, open-label, randomised controlled trial. Lancet Oncol. 2016;17(5):577–89. https://doi.org/10.1016/S1470-2045(16)30033-X
- Wu YL, Cheng Y, Zhou X, Lee KH, Nakagawa K, Niho S, Tsuji F, Linke R, Rosell R, Corral J, et al. Dacomitinib versus Gefitinib as first-line treatment for patients with EGFR-mutation-positive non-small-cell Lung cancer (ARCHER 1050): a randomised, open-label, phase 3 trial. Lancet Oncol. 2017;18(11):1454–66. https://doi.org/10.1016/S1470-2045(17)30608-3
- Kobayashi S, Boggon TJ, Dayaram T, Janne PA, Kocher O, Meyerson M, Johnson BE, Eck MJ, Tenen DG, Halmos B. EGFR mutation and resistance of non-small-cell Lung cancer to gefitinib. N Engl J Med. 2005;352(8):786–92. https://doi.org/10.1056/NEJMoa044238
- Liu Q, Luo Y, Li Z, Chen C, Fang L. Structural modifications on indole and pyrimidine rings of osimertinib lead to high selectivity towards L858R/T790M double mutant enzyme and potent antitumor activity. Bioorg Med Chem. 2021;36:116094. https://doi.org/10.1016/j.bmc.2021.116094
- Mok TS, Wu YL, Ahn MJ, Garassino MC, Kim HR, Ramalingam SS, Shepherd FA, He Y, Akamatsu H, Theelen WS, et al. Osimertinib or Platinum-Pemetrexed in EGFR T790M-Positive Lung Cancer. N Engl J Med. 2017;376(7):629–40. https:// doi.org/10.1056/NEJMoa1612674
- Wang J, Wu L. An evaluation of aumolertinib for the treatment of EGFR T790M mutation-positive non-small cell Lung cancer. Expert Opin Pharmacother. 2022;23(6):647–52. https://doi.org/10.1080/14656566.2022.2050213

Publisher's Note

Springer Nature remains neutral with regard to jurisdictional claims in published maps and institutional affiliations.