CASE REPORT



Fascioliasis associated with chronic cholecystitis in a woman from Sistan and Baluchestan province, a non-endemic region in Southeastern Iran



Mohammad Shafiee¹, Saeid Nasibi^{2*}, Mohammad Reza Lashkarizadeh¹ and Majid Fasihi Harandi^{2*}

Abstract

Background Fascioliasis, caused by *Fasciola hepatica*, is a neglected zoonotic food-borne trematodiasis. The Caspian littoral in northern Iran is endemic for the disease, and human fascioliasis is well-known in that region. In the present study, we report the diagnosis, identification, and clinical management of a human case of fascioliasis associated with common bile duct (CBD) obstruction from a non-endemic remote area in southeastern Iran.

Case presentation A 42-year-old female was admitted to Afzalipour Medical Center hepatobiliary surgery ward in Kerman with abdominal pain for the past three months. Dilated biliary tract and an ill-defined mass in CBD were reported in abdominal ultrasonography and magnetic resonance cholangiopancreatography, respectively. During distal CBD operation, nine leaf-like motile flatworms were isolated. A morphological study confirmed all the isolates as *Fasciola*, and further molecular investigations, identified the flukes as *F. hepatica* using both pepck multiplex PCR and cox1 sequencing.

Conclusion Molecular and morphological findings of the study indicated the presence of human fascioliasis in the southeastern province of Sistan and Baluchestan in Iran. Fascioliasis is among the etiologies of chronic cholecystitis, and physicians should consider chronic cholecystitis associated with fascioliasis in the differential diagnosis. In the present report, endoscopic ultrasound was usefully applied for the accurate diagnosis of biliary fasciolosis.

Keywords Fasciolosis, Fasciola hepatica, Chronic cholecystitis, Endosonography, Case report

*Correspondence: Saeid Nasibi s.nasibi62@gmail.com Majid Fasihi Harandi fasihi@kmu.ac.ir; majid.fasihi@gmail.com ¹Research Center for Hydatid Disease in Iran, Dept of Surgery, Afzalipour Medical Center, School of Medicine, Kerman University of Medical Sciences, Kerman, Iran ²Research Center for Hydatid Disease in Iran, Dept of Parasitology, Afzalipour School of Medicine, Kerman University of Medical Sciences,



Kerman, Iran

© The Author(s) 2023. **Open Access** This article is licensed under a Creative Commons Attribution 4.0 International License, which permits use, sharing, adaptation, distribution and reproduction in any medium or format, as long as you give appropriate credit to the original author(s) and the source, provide a link to the Creative Commons licence, and indicate if changes were made. The images or other third party material in this article are included in the article's Creative Commons licence, unless indicated otherwise in a credit line to the material. If material is not included in the article's Creative Commons licence, unless indicated otherwise in a credit line to the material. If material is not included in the article's Creative Commons licence and your intended use is not permitted by statutory regulation or exceeds the permitted use, you will need to obtain permission directly from the copyright holder. To view a copy of this licence, visit http://creativecommons.org/licenses/by/4.0/. The Creative Commons Dublic Domain Dedication waiver (http://creativecommons.org/publicdomain/zero/1.0/) applies to the data made available in this article, unless otherwise stated in a credit line to the data.

Background

Fascioliasis is a zoonotic food-borne parasitic disease, mainly caused by the liver fluke, *Fasciola hepatica*, and *F. gigantica*. Human and livestock infection occurs by ingestion of metacercariae during the consumption of contaminated raw vegetables or drinking water. In humans, maturation of metacercaria into the adult fluke takes approximately 3 to 4 months [1]. Metacercariae excyst and penetrate through the gut wall into the abdominal cavity and migrate toward the liver and bile ducts, causing biliary fibrosis or bile duct obstruction and dilatation [2].

Fascioliasis can cause a spectrum of clinical presentation in the acute and chronic phases of the infection including gastrointestinal symptoms, abdominal pain in the right upper quadrant, hepatomegaly, mild hepatitis, chronic cholecystitis, cholangitis, fatigue, anemia, pancreatitis, and weight loss. Biliary tract obstruction by *F. hepatica* is rare and surgical intervention is recommended [3].

Human fascioliasis is well-known in Iran after two major epidemics in 1989 and 1999 in the northern province of Gilan. Subsequently, World Health Organization (WHO) considered Iran among the six most infected countries with serious concerns about Fasciola infection [4]. In Iran, the disease is most frequently seen in the humid regions of northern Gilan province, and few cases have been rarely reported from other parts of the country e.g., Yasuj, Lorestan, and Kermanshah in the west [5-7]. Moderate temperature, rainfall during the year, a high population of Lymnaeid freshwater snails as intermediate hosts, and large pastures for ruminants provide appropriate conditions for the transmission of fascioliasis in this area. This study presents a human case of fascioliasis associated with CBD obstruction from Saravan County, Sistan and Baluchestan province in the southeast of Iran.

Case presentation

A 42-year-old female with abdominal pain in the right upper quadrant (RUQ) for the past three months, was admitted to Afzalipour Medical Center hepatobiliary surgery ward in Kerman. The patient was a housewife living in rural areas of the southeastern province of Sistan and Baluchestan in Iran. (Fig. 1a). She reported very little raw vegetable consumption since she has been suffering from indigestion. No history of fever, weight loss, urticaria, diarrhea, jaundice, and cough was described. Remarkable laboratory findings include mild leukocytosis (WBC: 5700/mm3), anemia (RBC: 3.64×10⁶/mm3, Hb: 8.7 g/dl, HCT: 28.5%, MCV: 78.3 fl.), and hypoglycemia (FBS=77 mg/dl). Other serum factors like bilirubin, gamma-glutamyl transpeptidase (GGT), aspartate aminotransferase (AST), alanine aminotransferase (ALT), and alkaline phosphatase (ALP) were within normal range. A history of hypothyroidism was recorded in the patient hospital documents.

In abdominal ultrasonography, a dilated biliary tract was reported. Magnetic Resonance Cholangiopancreatography (MRCP) revealed dilated Common Bile Duct (CBD) and an ill-defined mass in CBD. Subsequently, Endoscopic Ultrasound (EUS) was performed by linear echo-endoscope. EUS reported a hyperechoic parenchyma in the liver seen without intrahepatic stone and normal left adrenal. CBD was dilated and measured at 15 mm and 8 mm in proximal and distal parts, respectively. CBD contained a large 14 mm in diameter mass lesion. Gallbladder had a lot of sludge and micro lithiasis. In the pancreas, dilated pancreatic duct was measured at 4 mm at the neck. The patient underwent laparotomy for CBD exploration. Cholecystectomy was performed. Distal CBD was opened up, and nine leaf-like motile flatworms were found with thick bile discharge. (Fig. 1b-e) The organisms were preserved in 70% ethanol for further investigations. A single dose of oral triclabendazole (10 mg/kg) was administered. The patient was discharged in good condition 14 days after admission. On the 5th post op seven months after hospital discharge, her health condition was satisfactory.

Morphological and molecular characterization of the organisms was performed in the Department of Medical Parasitology, Kerman University of Medical Sciences. The organisms were identified as helminths belonging to the class Trematoda. The flukes were morphometrically studied, and the body length and width were measured using a digital caliper. The length and width of the flukes were 17.4–26.7 mm and 12.1–14.6 mm, respectively.

For molecular identification, a small piece of the posterior parts of the flukes was cut, and DNA extraction was performed. According to previous studies, fragments of the single-copy genes phosphoenol- pyruvate carboxykinase (pepck) were amplified from nuclear DNA by multiplex PCR assay [8, 9]. The PCR products were run on a 1.5% agarose gel. (Fig. 2)

For phylogenetic analysis, a 500 bp partial mitochondrial cytochrome c oxidase subunit 1 (cox1) gene fragment was amplified by Ita8: ACGTTGGATCATA-AGCGTGT and Ita9: CCTCATCCAACATAACC [10]. The PCR products were sequenced by Sanger sequencing, and the sequence data were published in GenBank under the Accession Number OP600486- OP600489. Phylogenetic analysis was performed by MEGA 6.0 as described elsewhere. The phylogenetic tree was inferred by Maximum Likelihood method based on Kimura 2parameter model with 1000 bootstrap replicates. Specific identification was also confirmed by comparison with the known sequences of the corresponding species in Gen-Bank (Fig. 3). All the *Fasciola* isolates were identified as *E. hepatica* using both pepck multiplex PCR and cox1

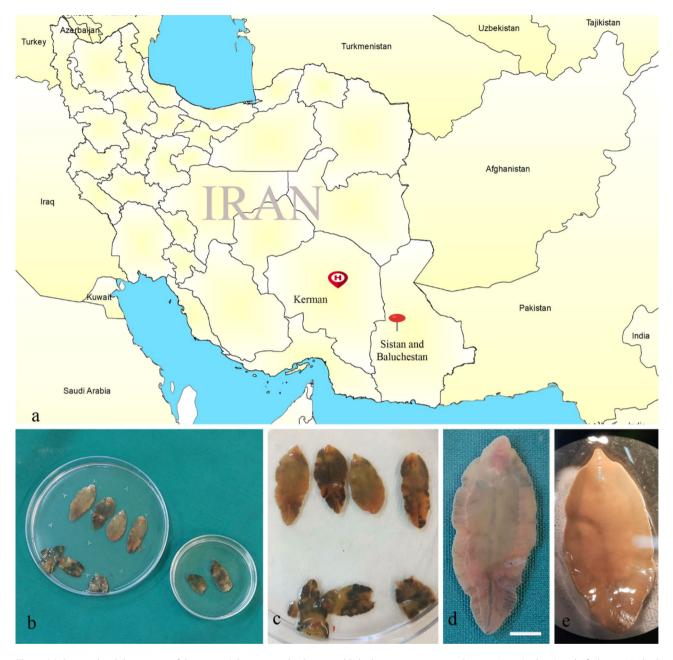

Fig. 1 (a) Geographical description of the patient's location in the Sistan and Baluchestan province, southeastern Iran (red pin) and Afzalipour Medical Center in Kerman (red H symbol). (b-e) Adult worms of *Fasciola hepatica* extracted from distal parts of the common bile duct of a 42-year-old female patient. scale bar: 5 mm

sequencing. DNA sequence polymorphism analysis using DnaSP V.6.12.03 software revealed four haplotypes and five polymorphic sites in the 423 bp fragment among the nine sequenced isolates.

Discussion

Fascioliasis is common in many parts of the world, particularly in areas where traditional livestock husbandry is a common practice. In recent years the number of human fascioliasis has increased drastically with the estimates ranging from 2.4 million to 17 million people infected [11]. Fascioliasis is endemic in many countries in Asia including Iran, Pakistan, and Afghanistan. According to 41 studies in 13 Asian countries during 2000–2015, fascioliasis among cattle has been estimated at 0.7-69.2% followed by buffaloes (2.1–68.0%), sheep (0.4–31.4%), and goats (0.0–47.0%) [12]. Sistan and Baluchestan province in southeastern Iran is neighbor to Pakistan and Afghanistan. In Pakistan, fascioliasis is mainly caused by *F. gigantica* as the predominant *Fasciola* species, and

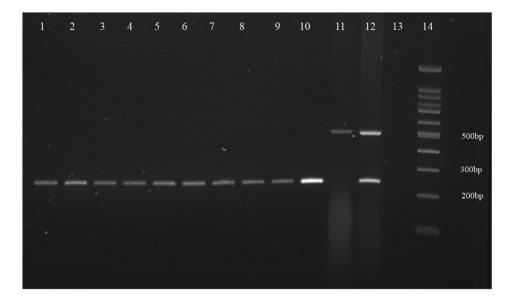

Fig. 2 Multiplex PCR amplification of pepck gene of *Fasciola* flukes. 1–9: *Fasciola* isolates from the patient; 10–12: Control species: 10: *F. hepatica*, 11: *F. gigantica*, 12: Intermediate forms of *Fasciola*; 13: No-template control; 14: DNA size marker

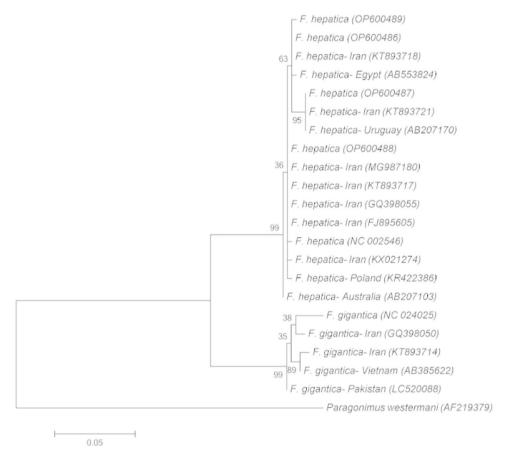

Fig. 3 Molecular phylogenetic analysis of *Fasciola* species based on partial cox1 gene sequences from different geographical locations. Maximum Likelihood method based on Kimura 2-parameter model was used in the analysis. Four haplotypes of the *Fasciola* flukes isolated from a 42-year-old female patient were deposited in NCBI GenBank under the accession numbers, OP600486-OP600489. Evolutionary analyses were performed in MEGA-6.

the overall prevalence in humans and livestock in the region was reported as 0.3% and 20.1%, respectively [12, 13]. Animal fascioliasis in Sistan and Baluchestsn has been investigated from 2008 to 2016. A Survey in four slaughterhouses in Sistan and Baluchestan province showed 3.1% of cattle livers were condemned due to *Fasciola* infections [14]. Lymnaeid freshwater snails, known as the intermediate hosts of *Fasciola* species have been found throughout Sistan and Baluchestan province [15], however no study has been performed to determine the extent of the snails infection with the larval stages of *Fasciola*.

Fascioliasis comprises two main stages: acute or liver phase occurs for about eight weeks when immature juvenile worm migrate from the small intestine to the liver and sometimes other organs through the abdominal cavity. At this stage, the excretory-secretory products synthesized by the fluke are responsible for abdominal pain, anemia, urticaria, diarrhea, and hyper-eosinophilia. The chronic or biliary phase begins following the acute phase during which the juveniles develop into the adult worms and release eggs. [16, 17].

In the present study, we report a human case of fascioliasis in a non-endemic region with a hot and dry climate in Southeastern Iran. This is a significant finding because the patient reports no history of traveling to endemic regions. Our knowledge of the epidemiology and transmission of fascioliasis in Iran, out of the wellknown foci of the disease in the north is poor. The transmission of the disease in the north of the country follows the pattern named "Caspian pattern" with a relatively high number of human and animal cases per year with an average annual temperature and humidity of about 13.2–19.2°C and 76–88%, respectively [18]. Most human cases have been limited to the northern province of Gilan, however recently an endemic focus of fascioliasis has been reported from Kohgiluyeh and Boyer Ahmad in the southwest of Iran [19, 20]. The patient of the present report lives in a hot and dry region in southeast Iran. Another case of fascioliasis was reported from this region in 2013 in a 61-year-old man with chronic cholecystitis. During the surgery, one adult Fasciola worm was found in his gall bladder, however no molecular investigation was performed to identify the helminth at the species level. The patient reported consuming fresh vegetables and no history of travel to the endemic regions of fascioliasis in Iran [21]. Findings of a serological survey in Sistan and Baluchestan province indicated the presence of anti-*Fasciola* antibody in 2.4% of the subjects [22]. Our report is the second report from this region. In the north of the country, human consumption of wild vegetables such as "Chuchagh", "Bineh" and "Khalvash" is common, however the present patient is from an arid area with low rainfall and a dry climate. Moreover, wild vegetable consumption is not common in the region; nonetheless some of the residents consume local vegetables called Kakolak or Siahshour (*Suaeda fruticosa*), Sowzi (*Cardaria draba*), and Goshook (*Alhagi maurorum* which can be a potential source of infection. Further field studies are required to understand the epidemiological status of fascioliasis in

Morphological and molecular analyses of the helminths from our patient identified the isolates as *F. hepatica*. Isolating adult worms during surgery is a rare observation in the literature [1, 23, 24]. Also, the number of parasites has varied from 1 to 12 worms in different studies [1, 24–27]. Most of the human cases of fascioliasis in Iran have been identified as *F. hepatica*. Nevertheless, the first molecular confirmation of *F. gigantica* was reported in a woman from a village near Mianeh, northwest of the country [28]. In the present study based on molecular investigation and phylogenetic analysis four haplotypes and five polymorphic sites were found among the nine sequenced isolates. The relatively high haplotype variation among the isolates from a patient can suggest that the patient has been frequently exposed to the parasite.

Right upper quadrant, fever, malaise, leukocytosis, weight loss, urticaria, anemia, epigastric pain, sweating, anorexia, jaundice, and hyper-eosinophilia are the most common presentations of human fascioliasis reported from sporadic cases from various parts of the country [18, 26]. Fascioliasis might cause acute attacks of cholangitis, cholecystitis, and biliary obstruction. The formation of stones due to fascioliasis is also possible. Acute cholecystitis due to Fasciola infection is sporadically reported [29]. In moderate and heavy infections mechanical obstruction of the bile ducts and gallbladder is expected due to the large body of these trematodes [26, 30-32]. The diagnosis can be supported by imaging methods. Sonography appears to be more sensitive than computed tomography in the chronic phase because some specific characters including thickening of the major bile ducts, motile or dead parasites within the ducts or gallbladder, mild dilatation, and edema of the biliary ducts are readily detected by ultrasound [33]. Conventional biliary ultrasonography in fasciolosis usually reveals dilatation and irregular thickened walls with the worms seen as vermiform structures without acoustic shadowing. Only a few reports have described the removal of living flukes (e.g., *F. hepatica*) from the biliary tract [24, 34, 35].

Conclusion

the region.

Fascioliasis is among the etiologies of chronic cholecystitis, and physicians should consider chronic cholecystitis associated with fascioliasis in the differential diagnosis. Ultrasonography is believed to be helpful in the diagnosis of biliary fasciolosis, however it may miss distal CBD lesions. EUS is an accurate tool for exploring the lower biliary tree. As described in other studies, the role of MRCP and EUS in the biliary fasciolosis diagnosis is documented in the present report.

Abbreviations

ADDIEVIATIONS	
CBD	Common bile duct
PCR	Polymerase chain reaction
Pepck	phosphoenol pyruvate carboxykinase
Cox	Cytochrome c oxidase subunit 1
WHO	World Health Organization
RUQ	Right upper quadrant
WBC	White blood cells
RBC	Red blood cells
Hb	Hemoglobin
HCT	Hematocrit
MCV	Mean Corpuscular Volume
FBS	Fasting blood sugar
GGT	Gamma-glutamyl transpeptidase
AST	Aspartate aminotransferase
ALT	Alanine aminotransferase
ALP	alkaline phosphatase
MRCP	Magnetic Resonance Cholangiopancreatography
EUS	Subsequently Endoscopic Ultrasound
DNA	Deoxyribonucleic acid
ELIC A	

ELISA Enzyme-linked immunosorbent assay

Supplementary Information

The online version contains supplementary material available at https://doi.org/10.1186/s12879-023-08310-z.

Supplementary Material 1

Acknowledgements

The authors would like to thank Afzalipour Medical Center and Vice-Chancellor for Research and Technology, Kerman University of Medical Sciences.

Author contributions

MS was involved in case identification, clinical examinations, diagnosis, patient management and operation. SN performed clinical data collection, molecular diagnosis, data analysis and writing the draft manuscript. ML helped in clinical diagnosis and management. MFH was involved in the diagnosis and management of the patient, helminths collection and preparations, and morphological and molecular identification. All the authors read and approved the final version of the manuscript.

Funding

No funding was received for this work.

Data Availability

Patient samples including the helminths and DNA specimens are deposited in the Department of Parasitology, Kerman University of Medical Sciences. The datasets generated and analyzed during the current study are available in the NCBI repository with the accession numbers OP600486-OP600489.

Declarations

Ethics approval and consent to participate

The study was approved by the ethical review committee of Kerman University of Medical Sciences, approval code IR.KMU.REC.1398.475.

Consent for publication

Informed consent was obtained from the patient for publication of the study.

Competing interests

The authors declare that they have no competing interests.

Received: 3 January 2023 / Accepted: 6 May 2023 Published online: 19 May 2023

References

- 1. Aminian K, Rezayat KA, Shafaghi ATR. Living Fasciola hepatica in biliary tree: a case report. Ann Hepatol. 2012;11:395–8.
- Lim JH, Mairiang E, Ahn GH. Biliary parasitic diseases including clonorchiasis, opisthorchiasis and fascioliasis. Abdom Imaging. 2008;33:157–65.
- Bafandeh Y, Daghestani DRS. Biliary tract obstruction due to Fasciola hepatica managed by ERCP. Iran J Med Sci. 2003;28:43–5.
- 4. Mitra AK. AM. Neglected tropical diseases: epidemiology and global burden. Trop Med Infect Dis. 2017;2.
- Sarkari B, Ghobakhloo N, Moshfea AA, Eilami O. Seroprevalence of human fasciolosis in a New-Emerging Focus of Fasciolosis in Yasuj District, Southwest of Iran. Iran J Parasitol. 2012;7:15–20.
- Bozorgomid A, Nazari N, Kia EB, Mohebali M, Hajaran H, Heydarian P, et al. Epidemiology of fascioliasis in Kermanshah Province, western Iran. Iran J Public Health. 2018;47:967–72.
- Heydarian P, Ashrafi K, Esboei BR, Mohe-Bali M, Kia B, Aryaeipour M, et al. Emerging cases of Fascioliasis in Lorestan Province, Western Iran: Case Series Report. eprints lums ac ir. 2021;50:195–200.
- Tang M, Zhou Y, Liu Y, Cheng N, Zhang J, Xu X. Molecular identification and genetic-polymorphism analysis of Fasciola flukes in Dali Prefecture, Yunnan Province, China. Parasitol Int. 2021;85:102416.
- Tang M, Zhou Y, Liu Y, Cheng N, Zhang J, Xu X. Novel methods for the molecular discrimination of Fasciola spp. on the basis of nuclear proteincoding genes. Parasitol Int. 2016;65:180–3.
- Itagaki T, Kikawa M, Sakaguchi K, Shimo J, Terasaki K, Shibahara T, et al. Genetic characterization of parthenogenic Fasciola sp. in Japan on the basis of the sequences of ribosomal and mitochondrial DNA. Parasitology. 2005;131:679–85.
- 11. Ashrafi K. The status of human and animal fascioliasis in Iran: a narrative review article. Iran J Parasitol. 2015;3:306.
- Rizwan M, Khan MR, Afzal MS, Manahil H, Yasmeen S, Jabbar M et al. Prevalence of Fascioliasis in Livestock and Humans in Pakistan: A Systematic Review and Meta-Analysis. Trop Med Infect Dis. 2022;7.
- Chaudhry U, Van Paridon B, Shabbir MZ, Shafee M, Ashraf K, Yaqub T, et al. Molecular evidence shows that the liver fluke Fasciola gigantica is the predominant Fasciola species in ruminants from Pakistan. J Helminthol. 2016;90:206–13.
- Khedri J, Radfar MH, Nikbakht B, Zahedi R, Hosseini M, Azizzadeh M, et al. Parasitic causes of meat and organs in cattle at four slaughterhouses in Sistan-Baluchestan Province, Southeastern Iran between 2008 and 2016. Vet Med Sci. 2021;7:1230–6.
- Mansoorian A. Some freshwater gastropods from Baluchestan and Sistan province. J Fac Vet Med Univ Tehran. 2000;3:49–51.
- 16. Milbourne EAHM. Eosinophil differentiation in response to Fasciola hepatica and its excretory/secretory antigens. Int J Parasitol. 1993;23:1005–9.
- Hawn TR, Jong EC. Update on hepatobiliary and pulmonary flukes. Curr Infect Dis Rep. 1999;1:427–33.
- Article R. The Status of Human and Animal Fascioliasis in Iran. Narrative Rev Article. 2015;10:306–28.
- Hosseini G, Sarkari B, Moshfe A, Motazedian MHKS. Epidemiology of human fascioliasis and intestinal helminthes in rural areas of Boyer-Ahmad Township, Southwest Iran; a population based study. Iran J Public Health. 2015;44:1520–5.
- Shafiei R, Sarkari B, Sadjjadi SM, Mowlavi GR, Moshfe A. Molecular and morphological characterization of Fasciola spp. isolated from different host species in a newly emerging focus of human fascioliasis in Iran. Vet Med Int. 2014.
- 21. Alavi-Naini R, Sharifi-Mood B, Khazaei AR, Khorgami P. A case of Fascioliasis from South-East of Iran. Zahedan J Res Med Sci. 2013;15:40.
- 22. Hoseini H, Etemadi S. Seroprevalence of Human Fascioliasis Using ELISA in Sistan and Baluchestan Province, Southeast of Iran. Thrita. 2020;9.
- 23. Bashiri H, Bozorgomid AHY. Biliary of Fascioliasis in Kermanshah Province, Western Iran Homayoon. Iran J Public Heal. 2021;50:215–6.
- 24. Niknam R, Kazemi MHML. Three living Fasciola Hepatica in the biliary tract of a woman. Iran J Med Sci. 2015;40:465.

- 25. Matin S, Joukar F, Yeganeh S, Daryakar AM-GF. Liver Abscess due to Fasciola hepatica: A Case Report of the North of Iran. Case Rep Infect Dis. 2022;25.
- Afrasiabian S, Ghaderi B, Babahajian A, Lotfi GBF. Human fascioliasis due to Fasciola hepatica in Kurdistan, Iran: a case report Shahla. Sci J Kurdistan Univ Med Sci. 2021;26:170–6.
- 27. Bafandeh Y, Daghestani D. Biliary tract obstruction due to Fasciola hepatica Managed by ERCP. Iran J Med Sci. 2003;28:43–5.
- Rokni MB, Bozorgomid A, Heydarian PAM. Molecular evidence of human fasciolosis due to Fasciola gigantica in Iran: a Case Report. Iran J Public Heal. 2018;47:750.
- 29. Sookaromdee P, Wiwanitkit V. Acute cholecystitis and helminthic infestation. J Acute Dis 2019; 2019;8:95–8.
- Mas-Coma S, Bargues MDVM. Diagnosis of human fascioliasis by stool and blood techniques: update for the present global scenario. Parasitology. 2014;141:1918–46.
- 31. Valero MA, Periago MV, Pé Rez-Crespo I, Rodríguez E, Jesú S, Perteguer M, Gárate T, et al. Assessing the validity of an ELISA test for the serological

diagnosis of human fascioliasis in different epidemiological situations. Wiley Online Libr. 2012;17:630–6.

- Sarkari BKS. Immunodiagnosis of human fascioliasis: an update of concepts and performances of the serological assays. J Clin diagnostic Res. 2017;11:OE05–OE10.
- Foley WDQF. The role of sonography in imaging of the biliary tract. Ultrasound Q. 2007;23:123–35.
- 34. Yadegarinia D, Tehrani S, Doosti Z. A 53-year-old man with intermittent colicky abdominal pain due to fasciola incarceration in common bile duct: a case report. Iran J Parasitol. 2018;13:664–8.
- 35. Moghadami M, Mardani M. Fasciola hepatica: a cause of obstructive jaundice in an elderly man from Iran. Saudi J Gastroenterol. 2008;14:208–10.

Publisher's Note

Springer Nature remains neutral with regard to jurisdictional claims in published maps and institutional affiliations.