# **CASE REPORT**

# **BMC Infectious Diseases**



# Skin infection by *Mycobacterium* farcinogenes-senegalense group in an immunocompetent patient: a case report

An-Yu Cheng and Chih-Hung Lee<sup>\*</sup>

# Abstract

**Background:** *Mycobacterium farcinogenes–senegalense* group mostly cause bovine farcy, which rarely infect human beings. We reported one case of cutaneous *Mycobacterium farcinogenes–senegalense* group infection in an immuno-competent victim.

**Case presentation:** A 66-year-old Taiwanese woman with hypertension developed tender nodules on her left dorsal foot for 2 months. Tissue culture identified *Mycobacterium farcinogenes–senegalense* group. The lesion was treated successfully with clarithromycin and sulfamethoxazole/trimethoprim, followed by surgical excision.

**Conclusions:** *Mycobacterium farcinogenes–senegalense* group infection should be considered as a potential pathogen of skin infection in immunocompetent patients.

**Keywords:** *Mycobacterium farcinogenes–senegalense* group, Skin infection, Cutaneous infection, Immunocompetent, Nontuberculous mycobacteria infection (NTM), Case report

# Background

*Mycobacterium farcinogenes–senegalense group* is rapidly growing, non-tuberculous mycobacterium that causes bovine farcy. Mostly documented in sub-Saharan Africa, *Mycobacterium farcinogenes* and *Mycobacterium senegalense* result in chronic suppurative granulomas of skin and lymphatics in cattle. They are closely related to *Mycobacterium fortuitum and Mycobacterium houstonense.* In fact, *Mycobacterium farcinogenes–senegalense group* rarely affects human beings. [1]

# **Case presentation**

A 66-year-old Taiwanese woman, who was free from immunocompromised conditions including diabetes mellitus or acquired immunodeficiency syndrome, developed enlarging tender nodules on her left dorsal foot for

\*Correspondence: dermlee@gmail.com

2 months. Two months prior to this presentation, her left dorsal foot was traumatized by the spring of a trashed mattress. Physical exam showed reddened, indurated, and confluent nodules with pus discharge (Fig. 1). She was afebrile and she denied other constitutional symptoms. She initially tried acupuncture on the left lower leg for but failed. 10 days of empirical oral amoxicillin clavulanate (Augmentin<sup>®</sup> 1250 mg/day) were administered after the sampling of the pus. Though the culture turned out to be negative, the lesion deteriorated. To exclude atypical infection, we performed skin biopsy for pathology exam, as well as fungal and mycobacterial culture.

Microscopically, skin specimen demonstrated dermal suppurative granulomas composed of histiocytes and multinucleated giant cells. A few acid-fast bacilli were identified by Ziehl–Neelsen stain. 14 days after the culture, wheat-colored colonies developed (Fig. 2). Using Matrix assisted laser desorption ionization-time of flight mass spectrometry (MALDI-TOF MS; Bruker's MALDI Biotyper, Bruker Libraries/Mycobacteria



© The Author(s) 2022. **Open Access** This article is licensed under a Creative Commons Attribution 4.0 International License, which permits use, sharing, adaptation, distribution and reproduction in any medium or format, as long as you give appropriate credit to the original author(s) and the source, provide a link to the Creative Commons licence, and indicate if changes were made. The images or other third party material in this article are included in the article's Creative Commons licence, unless indicated otherwise in a credit line to the material. If material is not included in the article's Creative Commons licence and your intended use is not permitted by statutory regulation or exceeds the permitted use, you will need to obtain permission directly from the copyright holder. To view a copy of this licence, visit http://creativecommons.org/licenses/by/4.0/. The Creative Commons Public Domain Dedication waiver (http://creativecommons.org/publicdomain/zero/1.0/) applies to the data made available in this article, unless otherwise stated in a credit line to the data.

Department of Dermatology, Kaohsiung Chang Gung Memorial Hospital and Chang Gung University College of Medicine, Kaohsiung, Taiwan

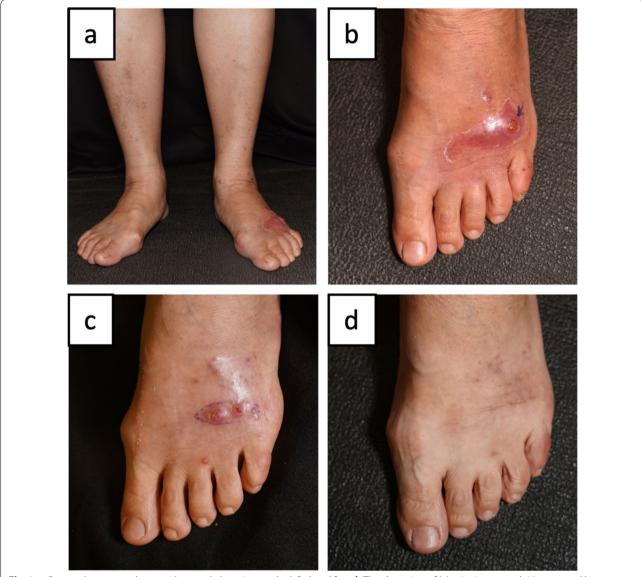

Fig. 1 a One erythematous plaque with central ulceration on the left dorsal foot. b The close view of (a). c Lesion at week 10 was cured by surgery. d No recurrence was found for 8 months

Library V2.0) to compare the extracted proteins from the colony to the reference, we successfully identified the pathogen to be the *Mycobacterium farcinogenes– senegalense group (MS score 1.94; MS score* 1.800–1.999 for species level for mycobacteria). After confirming the pathogen, the antibacterial regimens, featuring the combination of oral clarithromycin (1000 mg/day) and sulfamethoxazole/trimethoprim (Baktar<sup>®</sup>, 1960 mg/ day), were administered for 2 months. Nevertheless, sulfamethoxazole/trimethoprim was held 2 weeks later due to hyperkalemia. The skin lesion resolved gradually thereafter and the residual lesion was eventually cured by surgical removal (Fig. 1d).

# **Discussion and conclusions**

MALDI-TOF MS detects the bacterial protein profile and identifies organisms based on database. It provides simple, fast, and reliable identification in most *Mycobacterium* species and is a potential alternative laboratory method in routine clinical care [2, 3].

We report a human skin infection by *Mycobacterium farcinogenes-senegalense*, which usually causes bovine farcy, in an immunocompetent woman after traumatic

non-Hodgkin's lymphoma in Korea due to catheterrelated bloodstream infection [4]. An immunocompetent 67-year-old man in Hong Kong had prosthetic infection of Mycobacterium farcinogenes after receiving total hip arthroplasty [5]. An immunocompetent 3-year-old North American girl got soft tissue infection of Mycobacterium senegalense after traumatic injury [6]. A North American 55-year-old immunocompetent male developed chronic osteomyelitis of Mycobacterium senegalense after traumatic ankle fracture [7]. Some following cases of osteomyelitis related to Mycobacterium farcinogenes were reported. [8, 9]. We summarized the above-mentioned cases in Table 1. We reported an immunocompetent case of Mycobacterium farcinogenes-senegalense group soft tissue infection in Asia, indicating that the infection is worldwide and not limited to immunocompromised patients. Due to its rarity, the consensus of the standard treatment is lacking. Treatment may include amikacin, cefoxitin, clarithromycin, ciprofloxacin, doxycycline, erythromycin, imipenem, trimethoprim/sulfamethoxazole, which is similar to the regimens for rapidly growing mycobacterium. Drug sensitivity test could be beneficial. Surgical excision could be considered in localized lesion in immunocompetent hosts.

injury by rusty springs. The first human victim of *Mycobacterium senegalense* was a 49-year-old woman with

The conventional method in isolating bacterial strains from the tissue allows in vitro drug susceptibility test which is useful for clinical decision making. Using the MALDI-TOF method, we could only identify the strain as *Mycobacterium farcinogenes–senegalense* group. However, due to the institutional biosafety regulation, the sample was disposed once the lab data of MALDI-TOF was obtained. Therefore, we could not perform the drug susceptibility test at this point. Furthermore, the current database does not allow us to distinguish the species of these two closely related *Mycobacterium farcinogenes* and *Mycobacterium senegalense*.

In conclusion, we reported one rare *Mycobacterium farcinogenes–senegalense group* cutaneous infection in an immunocompetent patient in Taiwan. The lesion was partially resolved after 2 months of clarithromycin and finally cured by the surgical removal of the remaining. *Mycobacterium farcinogenes–senegalense group* infection should be considered as potential pathogen of skin infection.

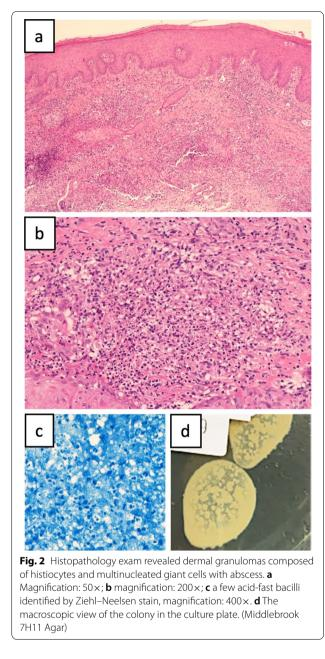

	Age/sex	Age/sex Immune state	Country	Species	Infection site	trauma	Treatment course
Oh et al. [4]	49/F	Immunocompro- mised (non-Hodg- kin's lymphoma)	Korea	M. senegalense	Blood stream (catheter related)	None	Imipenem/cilastatin and amikacin then cipro- floxacin and doxycycline for 4 weeks
Wong et al. [5]	67/F	Immunocompetent Hong Kong <i>M. farcinogenes</i>	Hong Kong	M. farcinogenes	Prosthetic joint	Prosthetic joint Toal hip arthroplasty	Surgical removal of implant and debridement; ciprofloxacin and doxycycline intravenously for 6 weeks and then orally for 3 months
Talavlikar et al. [6]	3/F	Immunocompetent America	America	M. senegalense	Soft tissue	Fish tank	Clarithromycin, trimethoprim/sulfamethoxazole and ciprofloxacin for 3 months
Maupin et al. [7]	55/M	Immunocompetent America	America	M. senegalense	Bone	Traumatic ankle fracture (motor vehicle collision: from the driver's seat into a pasture ditch)	Surgical removal of implant and debridement; imipenem, ciprofloxacin, and minocycline for 6 weeks, then imipenem, linezolid and azithromy- cin for 3 months, then linezolid, azithromycin, and doxycycline for another 3 months
Al Farsi et al. [8]	49/M	Immunocompro- mised (diabetes mellitus)	Oman	M. farcinogenes	Bone	Anterior cruciate ligament and medial menis- cal repair	Surgical removal of implant and debridement; ciprofloxacin and doxycycline for 6 months
Kashihara et al. [9] 37/M	37/M	Immunocompetent Japan	Japan	M. farcinogenes	Bone	Traumatic tibia and fibula fracture (concrete)	Surgical debridement, levofloxacin, amikacin, and rifampin for 12 months
Our case (2022)	66/F	Immunocompetent Taiwan	Taiwan	M. farcinogenes– senegalense group	Skin	Trashed mattress	Clarithromycin and sulfamethoxazole/trimetho- prim for 2 months followed by surgical excision (sulfamethoxazole/trimethoprim was discontin- ued at 2 weeks due to intolerance)

 Table 1
 Cases of Mycobacterium farcinogenes-senegalense group

#### Acknowledgements

We would like to thank Shu-shen Cheng for assisting with culture and species identification.

### Author contribution

AC collected, analyzed and interpreted the data, and wrote the manuscript. CL collected the data and revised the manuscript. Both authors read and approved the manuscript.

#### Funding

Not applicable.

#### Availability of data and materials

The datasets used and analyzed during the current study are available from the corresponding author on reasonable request.

## Declarations

## Ethics approval and consent to participate

The study is approved by Chang Gung Medical Foundation Institutional Review Board. (No. 20210134980)

#### Consent for publication

Written informed consent was obtained from the patient for publication of this case report and any accompanying images.

#### **Competing interests**

The authors declare that they have no competing interests.

Received: 20 January 2022 Accepted: 24 April 2022 Published online: 10 May 2022

#### References

- Hamid ME. Current perspectives on Mycobacterium farcinogenes and Mycobacterium senegalense, the causal agents of bovine farcy. Vet Med Int. 2014;2014:247906.
- Neuschlova M, Vladarova M, Kompanikova J, Sadlonova V, Novakova E. Identification of *Mycobacterium* species by MALDI-TOF mass spectrometry. Adv Exp Med Biol. 2017;1021:37–42.
- Rychert JA. Benefits and limitations of MALDI-TOF mass spectrometry for the identification of microorganisms. J Infectiol. 2019;2:1–5.
- Oh WS, Ko KS, Song JH, Lee MY, Ryu SY, Taek S, et al. Catheter-associated bacteremia by *Mycobacterium senegalense* in Korea. BMC Infect Dis. 2005;5:107.
- Wong TC, Chan WF, Tsang WL, Yeung SH, Ip FK. Mycobacterium farcinogenes infection after total hip arthroplasty. J Arthroplasty. 2005;20:684–7.
- Talavlikar R, Carson J, Meatherill B, Desai S, Sharma M, Shandro C, et al. *Mycobacterium senegalense* tissue infection in a child after fish tank exposure. Can J Infect Dis Med Microbiol. 2011;22:101–3.
- Maupin J, Cantrell A, Kupiec K, Melendez DP, Haleem AM. Mycobacterium senegalense osteomyelitis of the distal tibia: a case report. J Bone Joint Infect. 2019;4:140–5.
- Al Farsi F, Al Adawi B, Ba Tahir H, Al Mutani M, Adikaram C, Al Siyabi T, et al. Mycobacterium farcinogenes osteomyelitis of the proximal tibia: a case report. IDCases. 2021;25:e01194.
- Kashihara E, Fujita K, Yamamoto H, Odagaki T. Mycobacterium farcinogenes infection after fracture repair of the tibia and fibula. IDCases. 2022;28:e01468.

## **Publisher's note**

Springer Nature remains neutral with regard to jurisdictional claims in published maps and institutional affiliations.

#### Ready to submit your research? Choose BMC and benefit from:

- fast, convenient online submission
- thorough peer review by experienced researchers in your field
- rapid publication on acceptance
- support for research data, including large and complex data types
- gold Open Access which fosters wider collaboration and increased citations
- maximum visibility for your research: over 100M website views per year

#### At BMC, research is always in progress.

Learn more biomedcentral.com/submissions

