


CASE REPORT

Open Access



# A case report of native vertebral osteomyelitis caused by *Cutibacterium modestum*

Taiji Koyama<sup>1</sup>, Goh Ohji<sup>2,3\*</sup> , Masako Nishida<sup>2</sup>, Sho Nishimura<sup>3</sup>, Iku Shirasugi<sup>4</sup>, Kenichiro Ohnuma<sup>2</sup>, Mari Kusuki<sup>2</sup> and Kentaro Iwata<sup>3</sup>

## Abstract

**Background:** *Cutibacterium modestum* was named in 2020. *C. modestum* was previously called *Propionibacterium humerusii*. Several implant-associated infections caused by *Cutibacterium* species have been previously reported, but native vertebral osteomyelitis due to these bacteria has rarely been reported.

**Case presentation:** A 72-year-old man, who had previously received several nerve block injections for low back pain, was referred to our hospital for deterioration in back pain in the last 1 month. MRI findings were suggestive of L5-S1 vertebral osteomyelitis. Blood cultures and bone biopsy culture revealed the presence of Gram-positive bacilli. The isolate was identified as *C. modestum* by 16SrRNA gene sequencing. A diagnosis of vertebral osteomyelitis caused by *C. modestum* was made. Minocycline followed by oral amoxicillin was administered for 3 months. His symptom improved and did not recur after treatment completion.

**Conclusion:** A case of vertebral osteomyelitis caused by *C. modestum* was encountered. Although *C. modestum* is very similar to *C. acnes*, it could be accurately identified by 16SrRNA gene sequencing. This case represents the first documented *C. modestum* infection in humans.

**Keywords:** *Cutibacterium*, Vertebral osteomyelitis, Biochemical analysis, MALDI-TOF

## Background

The genus *Cutibacterium* was previously called *Propionibacterium*. *Cutibacterium* is a Gram-positive anaerobic bacterium that is a significant component of the human skin microbiota. A new species of *Propionibacterium* was reported in 2011 and named *Propionibacterium humerusii* [1]. Dekio and colleagues proposed renaming this bacterium *Cutibacterium modestum*. Here, we report the first documented *C. modestum* infection not associated with implant or direct medical procedure.

## Case presentation

A 72-year-old Japanese man was referred to our hospital for treatment of vertebral osteomyelitis. He had been followed by his primary care physician for lumbar spinal canal stenosis and type 2 diabetes mellitus. He had received several nerve block injections for his low back pain. One month prior to admission the patient's low back pain worsened when he visited his family physician. Magnetic resonance imaging (MRI) was performed, and findings were suggestive of L5-S1 vertebral osteomyelitis (Fig. 1).

On the day of admission, the patient's body temperature was 37.5 °C and all of his vital signs were within their normal reference ranges. The patient's back pain worsened by the straight leg raise test and he had no

\*Correspondence: gohohji@gmail.com

<sup>2</sup> Department of Clinical Laboratory, Kobe University Hospital, 7-5-2, Kusunoki-cho, Chuo-ku, Kobe, Hyogo, Japan

Full list of author information is available at the end of the article





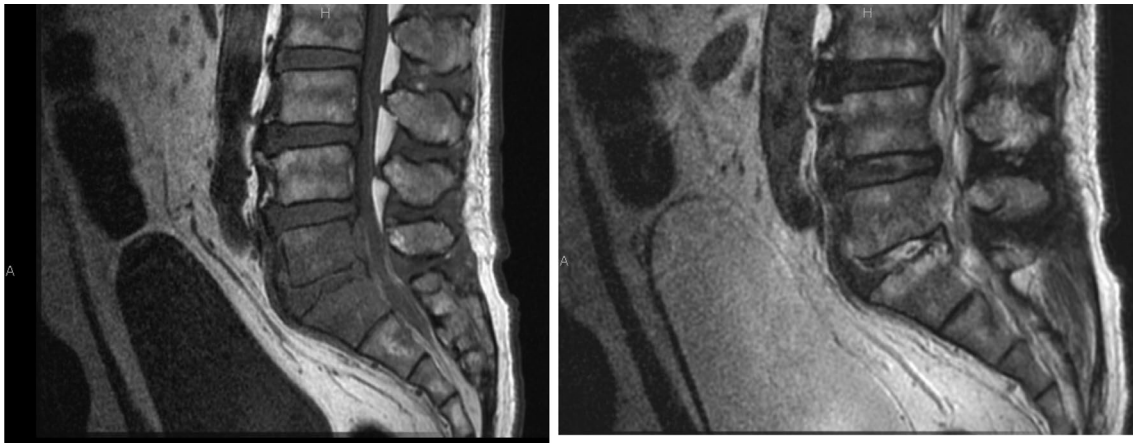

**Fig. 1** T1-weighted MRI (Left) and T2-weighted MRI (Right) images of suspected osteomyelitis at L5 and S1. T1-weighted MRI (Left) and T2-weighted MRI (Right) showed that intensity of L5 and S1 vertebrae were altered and vertebral osteomyelitis was suspected

neurologic deficits. His skin appearance around the L5-S1 vertebrae was normal. His lab values included a white blood cell count of  $9.6 \times 10^9$  cells/L, hemoglobin of 150 g/L, platelet count of  $31.7 \times 10^9$  cells/L, and C-reactive protein level of 139 mg/L. Computed tomography confirmed that there was no other site of infection other than at the lumbosacral junction, and transthoracic echocardiography did not find any evidence of endocarditis. Two sets of blood cultures were taken from different site on admission day. Each set contains an aerobic bottle and an anaerobic bottle. One anaerobic bottle turned out to be positive for Gram-positive bacilli on hospital day 7. Since we thought this Gram-positive bacilli might be a contamination, we treated him with only non-steroidal anti-inflammatory drugs on this time. Hospitalist also consulted to physical medicine and rehabilitation team. To confirm the causative organism of vertebral osteomyelitis percutaneous CT-guided needle biopsy on hospital day 8. Growth of Gram-positive bacilli was observed on the hemin and vitamin K1 (HK) semi-solid medium (Kyokuto Pharmaceutical Industrial Co., Ltd, Japan) of the biopsy culture. And Gram-positive bacilli from blood culture was also grown on the same medium. Non-hemolytic small colonies were observed on the Brucella HK agar from blood culture after 48 h of incubation under anaerobic conditions (Fig. 2). The isolated organism was identified using matrix-assisted laser desorption ionization-time of flight mass spectrometry (MALDI-TOF MS) with MALDI Biotyper Compass Version 4.1.70 software (Bruker Daltonik GmbH, Bremen, Germany). MALDI-TOF MS were difficult to identify the specimen, and the one of possibility bacterium was *C. acnes*. However, unlike *C. acnes*,



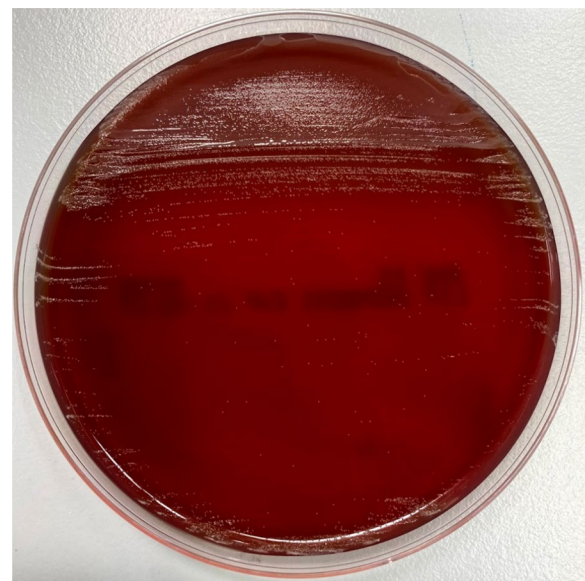

**Fig. 2** Culture colonies observed on Brucella HK agar after 48 h of incubation. After 48 h of incubation, small colonies were observed on Brucella HK agar from blood culture

this organism had a negative reaction to N-acetyl- $\beta$ -glucosaminidase, proline arylamidase, glycine arylamidase (Table 1).

To further characterize and identify the isolated organism, 16SrRNA gene sequencing using universal primers was performed as previously reported [2]. A Basic Local Alignment Search Tool (BLAST) search ([www.ncbi.nlm.nih.gov/BLAST](http://www.ncbi.nlm.nih.gov/BLAST)) for the 16S rRNA gene sequencing was performed using the taxonomy browser of the National Center for Biotechnology

**Table 1** Comparison of the biochemical findings of the novel bacteria compared with *Cutibacterium acnes*

Enzyme	Isolate		C. acnes (positive, %)	
	RapidID 32A (bioMérieux)	ANA II (Innovative Diagnostic Systems)	RapidID 32A (bioMérieux)	ANA II (Innovative Diagnostic Systems)
Urease	–	–	0	0
Arginine dihydrolase	Weak	N/A	62	N/A
α-Galactosidase	–	–	0	0
β-Galactosidase	–	–	69	5
β-Galactosidase-6-phosphate	–	N/A	0	N/A
α-Glucosidase	–	–	23	52
β-Glucosidase	–	–	0	0
α-Arabinosidase	–	–	0	0
β-Glucuronidase	–	N/A	0	N/A
N-Acetyl-β-glucosaminidase	Weak	Weak	90	88
Glutamic acid decarboxylase	–	N/A	0	N/A
α-Fucosidase	–	–	0	0
Arginine arylamidase	+	+	88	98
Proline arylamidase	–	–	100	98
Leucylglycine arylamidase	–	–	54	96
Phenylalanine arylamidase	–	–	8	48
Leucine arylamidase	–	N/A	69	N/A
Pyroglutamic acid arylamidase	–	–	1	71
Tyrosine arylamidase	–	N/A	8	N/A
Alanine arylamidase	–	N/A	85	N/A
Glycine arylamidase	–	–	91	98
Histidine arylamidase	–	N/A	8	N/A
Glutamyl glutamic acid arylamidase	–	N/A	0	N/A
Serine arylamidase	–	N/A	69	N/A
Mannose	+	N/A	46	N/A
Raffinose	–	N/A	0	N/A
Nitrate reduction	Weak	N/A	85	N/A
Indole	Weak	Weak	62	85

N/A not applicable

Information. The sequence result showed 100% similarity (1366/1366 bp) with a strain of *Propionibacterium humerusii* P08 (accession No. AFAM00000000.1); therefore, the isolate was identified as *P. humerusii* (*C. modestum*).

Prior to the precise identification of this organism with BLAST, the minimum inhibitory concentration of antibiotics was assessed with a broth microdilution method using Brucella broth (Eiken Co.) under anaerobic conditions (Table 2). According to these results we started intravenous minocycline therapy on hospital day 31. After correctly identifying the isolate, in reference to the European Committee on Antimicrobial

**Table 2** The minimum inhibitory concentration (MIC) of antibiotics of the novel bacterium

Antibiotics	MIC
Ampicillin	≤ 0.25
Ceftriaxone	≤ 8
Meropenem	≤ 8
Ampicillin/sulbactam	≤ 4/2
Piperacillin/tazobactam	≤ 16/4
Clindamycin	2
Minocycline	≤ 1
Moxifloxacin	≤ 2

Susceptibility Testing (EUCAST) breakpoints for *C. acnes* and Gram-positive anaerobes, we switched the antibiotics to oral amoxicillin. Hospitalist consulted to physical medicine and rehabilitation team. Patient was transferred to another hospital and continue physical therapy and rehabilitation. We continued amoxicillin for 3 months. The patient's symptoms improved and did not recur 2 years after treatment completion.

## Discussion and conclusions

*Cutibacterium modestum* was previously described as “*Propionibacterium humerusii*.” The DNA sequence of *C. modestum* is 89% similar to that of *C. acnes* [1]. Previous studies have reported that this bacterium can be detected in human skin [3, 4]. This organism was formally termed as “*Cutibacterium modestum*” in 2020 [5].

MALDI-TOF MS is widely used for bacterial identification and allows for the relatively easy and quick identification of microorganisms, including *C. acnes*. However, the predominant peaks on mass spectrometry of *C. modestum* are different compared with those of *C. acnes* and its subspecies [6]. MALDI-TOF MS originally suggested that our isolate was *C. acnes*. However, the log score 1.62 of this species was not adequate to accurately identify the bacteria on either the species or genus level. In addition, the biochemical qualities of this isolate, in particular glycine arylamidase and indole levels, were not consisting with those of *C. acnes* and other Cutibacterim species [7]. We therefore performed 16SrRNA sequencing of the isolate. Biochemical analysis was very important for distinguishing *C. modestum* from other Cutibacterium species.

Since the description of *Propionibacterium humerusii* in 2011 and its new name *C. modestum*, no literature has reported a clinical *C. modestum* infection in humans. We were able to successfully treat this patient using antibiotics alone in accordance with the EUCAST breakpoint for *C. acnes* and Gram-positive anaerobes [8]. However, whether our choice of antibiotic was appropriate is uncertain. Accumulation of clinical experience of human infection caused by *C. modestum* is required to answer this question.

Recently, an implant-associated *C. modestum* infection was reported [9]. Our case patient was diagnosed as native vertebral osteomyelitis. Implant-associated *C. acnes* infections have been previously reported [10, 11], as well as Cutibacterium species-related native vertebral osteomyelitis.

Growth of Cutibacterium species depends on the bacterial inoculum size. It took 7 days for blood culture growth in our case. This suggests low inoculum of bacteremia in this case. When Cutibacterium species is considered as causative pathogen, prolonged blood culture incubation might be feasible.

In conclusion, we reported the native vertebral osteomyelitis due to *C. modestum*. *C. modestum* is very similar to *C. acnes*, and may be misidentified as *C. acnes*. The biochemical characteristics and inadequate results of MALDI-TOF were very important for distinguishing this bacterium from other Cutibacterium species. Further microbiological and clinical investigations are required to better describe the management of *C. modestum* infections.

## Abbreviations

*C. modestum*: *Cutibacterium modestum*; *C. acnes*: *Cutibacterium acnes*; MRI: Magnetic resonance imaging; HK: Hemin and vitamin K1; MALDI-TOF MS: Matrix-assisted laser desorption ionization-time of flight mass spectrometry; BLAST: Basic Local Alignment Search Tool; *P. humerusii*: *Propionibacterium humerusii*; EUCAST: European Committee on Antimicrobial Susceptibility Testing.

## Acknowledgements

Not applicable.

## Author contributions

TK: data acquisition and analysis MN, KO and MK: data analysis, microbiology identification, IS: data acquisition and review of the manuscript, GO: data acquisition and analysis, review of the manuscript. TK, IS and GO were involved in the patient's care. SN and KI: review of the manuscript, analysis of published anaerobic bone and joint infection manuscript and data acquisition. All authors revised the manuscript. All authors read and approved the final manuscript.

## Funding

This research did not receive any specific grant from funding agencies in the public, commercial, or not-for-profit sectors.

## Availability of data and materials

The sequence determined by the 16SrRNA gene analysis of the *C. modestum* strain in our case is available in the International Nucleotide Sequence Database through the DNA Databank of Japan under the accession number LC414574. The datasets used and/or analyzed during the current study are available from the corresponding author on reasonable request. The sequencing data is available in NCBI GenBank, <https://www.ncbi.nlm.nih.gov/nucleotide/LC414574.1>.

## Declarations

### Ethics approval and consent to participate

This study was conducted in accordance with the Declaration of Helsinki and national and institutional standards. The patient provided written informed consent for the anonymous collection and use of her data for research purposes.

### Consent for publication

The patient signed the consent form and provided consent for publication of this report; a copy of the written consent is available for perusal.

### Competing interests

The authors declare that they have no competing interests.

### Author details

<sup>1</sup>Department of Medical Oncology and Hematology, Kobe University Hospital, 7-5-2, Kusunoki-cho, Chuo-ku, Kobe, Hyogo, Japan. <sup>2</sup>Department of Clinical Laboratory, Kobe University Hospital, 7-5-2, Kusunoki-cho, Chuo-ku, Kobe, Hyogo, Japan. <sup>3</sup>Department of Infectious Diseases, Kobe University Hospital, 7-5-2, Kusunoki-cho, Chuo-ku, Kobe, Hyogo, Japan. <sup>4</sup>Department of Rheumatology, Kobe University Hospital, 7-5-2, Kusunoki-cho, Chuo-ku, Kobe, Hyogo, Japan.

Received: 23 October 2021 Accepted: 4 April 2022  
Published online: 11 April 2022

## References

1. Butler-Wu SM, Sengupta DJ, Kittichotirat W, Matsen FA 3rd, Bumgarner RE. Genome sequence of a novel species, *Propionibacterium humerusii*. *J Bacteriol*. 2011;193(14):3678.
2. Sakamoto M, Suzuki M, Umeda M, Ishikawa I, Benno Y. Reclassification of *Bacteroides forsythus* (Tanner et al. 1986) as *Tannerella forsythensis* corrig., gen. nov., comb. nov. *Int J Syst Evol Microbiol*. 2002;52(Pt 3):841–9.
3. Fitz-Gibbon S, Tomida S, Chiu BH, Nguyen L, Du C, Liu M, Elashoff D, Erfe MC, Loncaric A, Kim J, et al. *Propionibacterium acnes* strain populations in the human skin microbiome associated with acne. *J Invest Dermatol*. 2013;133(9):2152–60.
4. Liu J, Yan R, Zhong Q, Ngo S, Bangayan NJ, Nguyen L, Lui T, Liu M, Erfe MC, Craft N, et al. The diversity and host interactions of *Propionibacterium acnes* bacteriophages on human skin. *ISME J*. 2015;9(9):2078–93.
5. Dekio I, Sakamoto M, Suzuki T, Yuki M, Kinoshita S, Murakami Y, Ohkuma M. *Cutibacterium modestum* sp. Nov., isolated from meibum of human meibomian glands, and emended descriptions of *Cutibacterium granulorum* and *Cutibacterium namnetense*. *Int J Syst Evol Microbiol*. 2020;70(4):2457–62.
6. Dekio I, McDowell A, Sakamoto M, Tomida S, Ohkuma M. Proposal of new combination, *Cutibacterium acnes* subsp. *elongatum* comb. Nov., and emended descriptions of the genus *Cutibacterium*, *Cutibacterium acnes* subsp. *acnes* and *Cutibacterium acnes* subsp. *defendens*. *Int J Syst Evol Microbiol*. 2019;69(4):1087–92.
7. Corvec S. Clinical and biological features of *Cutibacterium* (formerly *Propionibacterium*) *avidum*, an underrecognized microorganism. *Clin Microbiol Rev*. 2018;31(3):e00064-17.
8. The European Committee on Antimicrobial Susceptibility Testing. Breakpoint tables for interpretation of MICs and zone diameters, version 10.0, 2020. [http://www.eucast.org/clinical\\_breakpoints/](http://www.eucast.org/clinical_breakpoints/).
9. Goldenberger D, Sogaard KK, Cuenod A, Seth-Smith H, de Menezes D, Vandamme P, Egli A. *Cutibacterium modestum* and “*Propionibacterium humerusii*” represent the same species that is commonly misidentified as *Cutibacterium acnes*. *Antonie Van Leeuwenhoek*. 2021;114(8):1315–20.
10. Torrens C, Bellosillo B, Gibert J, Alier A, Santana F, Prim N, Corvec S. Are *Cutibacterium acnes* present at the end of primary shoulder prosthetic surgeries responsible for infection? Prospective study. *Eur J Clin Microbiol Infect Dis*. 2022;41(1):169–73.
11. Bumgarner RE, Harrison D, Hsu JE. *Cutibacterium acnes* isolates from deep tissue specimens retrieved during revision shoulder arthroplasty: similar colony morphology does not indicate clonality. *J Clin Microbiol*. 2020;58(2):e00121-19.

## Publisher's Note

Springer Nature remains neutral with regard to jurisdictional claims in published maps and institutional affiliations.

Ready to submit your research? Choose BMC and benefit from:

- fast, convenient online submission
- thorough peer review by experienced researchers in your field
- rapid publication on acceptance
- support for research data, including large and complex data types
- gold Open Access which fosters wider collaboration and increased citations
- maximum visibility for your research: over 100M website views per year

At BMC, research is always in progress.

Learn more [biomedcentral.com/submissions](https://biomedcentral.com/submissions)

